

《单词百科:atheromatous是什么意思?atheromatous怎么发音?atheromatous的解释和用法》

英语单词atheromatous是什么意思?atheromatous怎么读?atheromatous怎么发音?简答网为您整理了atheromatous的解释、用法、例句、词组等相关学习资料。下面跟小编一起来看看吧！



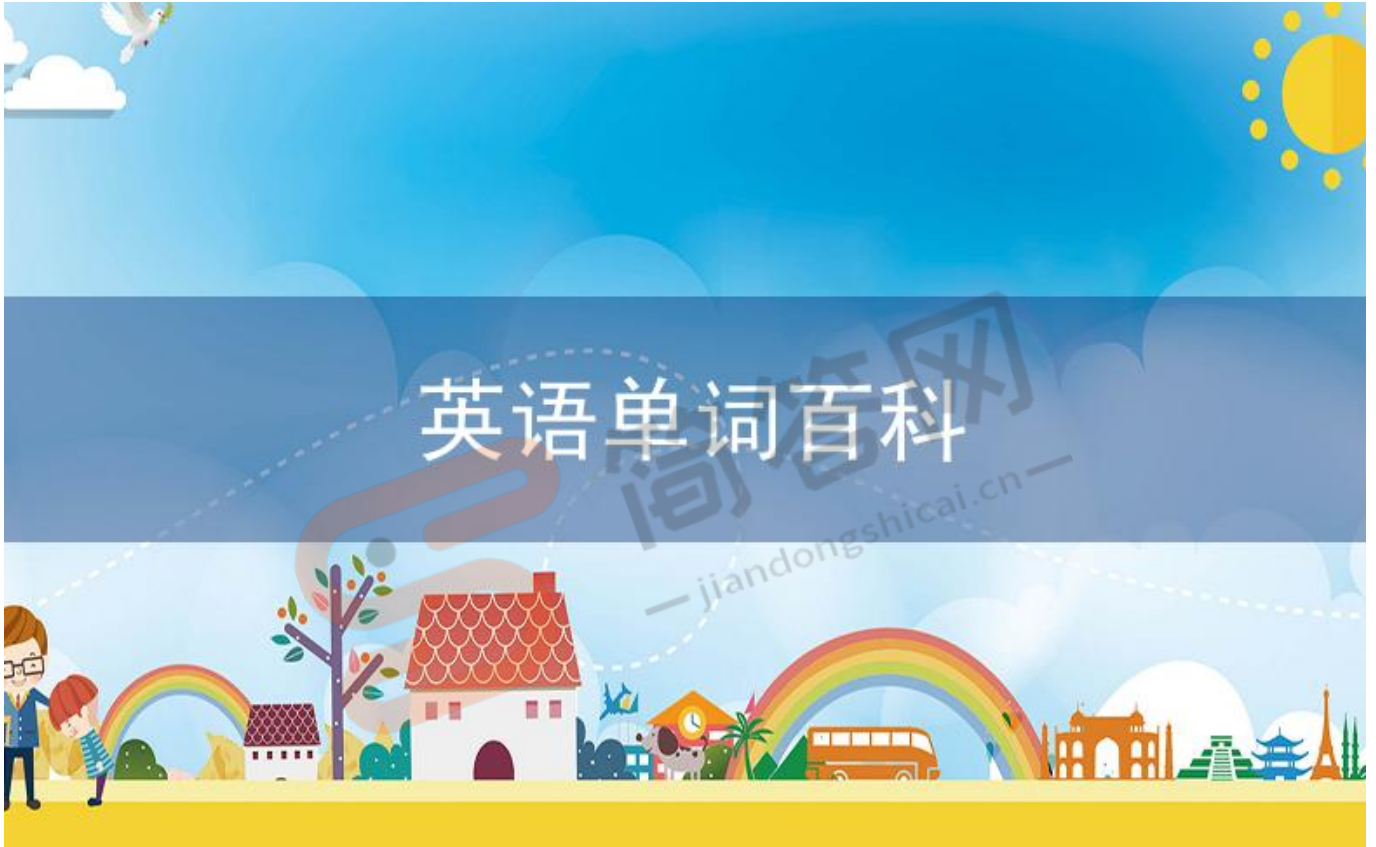

atheromatous怎么读

atheromatous的读音:[ˈe ðər m t s]

atheromatous的意思

1、adj.动脉粥样化的，粉瘤的；

atheromatous的相关词组

1、atheromatous cyst 粉瘤囊肿；

2、atheromatous ulcer 粥样化性溃疡;

3、atheromatous plaque 粥样斑块;

atheromatous的双语例句

1、The lumen is large, without any narrowing atheromatous plaque.

腔较大, 不伴有动脉粥样硬化斑块引起的管腔狭窄.

2、The open , needle-like spaces in the atheromatous plaque are cholesterol clefts.

在粥样斑块中看到的针状空隙即为胆固醇结晶.

3、The atheromatous plaque were detected in CCA (64.2 %) and BIF (29.4 %)

斑块发生部位以CCA最多 (64.2%), 其次是BIF (29.4%).

4、AIM To investigate the role of intimal neovascularization in atheromatous plaque under the control of inflammation.

目的为研究在控制炎症水平的情况下内膜新生血管在动脉粥样斑块发生、发展中所起到的具体作用.

5、Thrombus formation and inflammation play a key role in the rupture of atheromatous plaque.

血栓和炎症是粥样斑块破裂的关键环节.

6、Objective To understand the association of carotid atheromatous sclerosis with coronary artery disease in hypercholesterolemic patients.

目的:以颈动脉作为“窗口”,探讨高血脂患者颈动脉粥样硬化斑块与其冠状动脉病变之间关系.

7、Despite this ulceration, atheromatous emboli are rare (or at least, complications of them are rare).

即使这样溃疡和 血栓 形成是少见的,或者说动脉粥样硬化的复合病变是少见的.

8、Microscopically , the aortic atheromatous plaque is thicker than the remaining media at the right.

动脉粥样斑块比右边残存的动脉中膜要厚.

以上是简答网为您整理的atheromatous怎么读的相关信息，希望对大家有一定的帮助。查看更多关于atheromatous的用法、atheromatous的释义、atheromatous的相关详情请点击：<https://dict.jiandongshicai.cn/atheromatous>

