

《单词百科:laparotomy是什么意思?laparotomy怎么发音?laparotomy的解释和用法》

英语单词laparotomy是什么意思?laparotomy怎么读?laparotomy怎么发音?简答网为您整理了laparotomy的解释、用法、例句、词组等相关学习资料。下面跟小编一起来看一看吧！



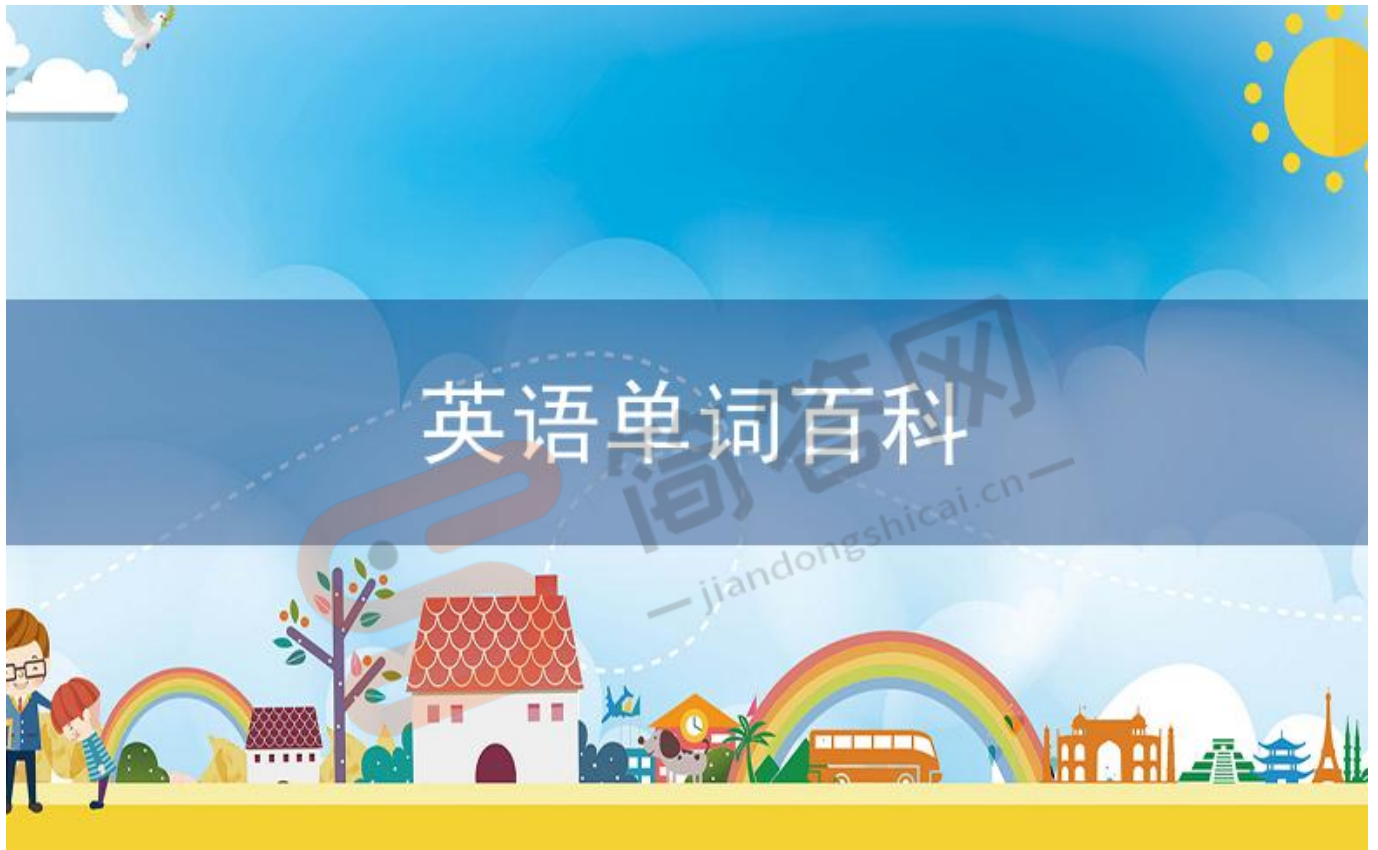

laparotomy怎么读

laparotomy的读音:[, læp ə ' r ɒ t ə mi]

laparotomy的意思

1、n.剖腹手术;

laparotomy的双语例句

1、 Under the impression of peritonitis, appendectomy was done for perforated appendicitis during laparotomy.

在腹膜炎的诊断下,他接受剖腹探查,同时切除穿孔的阑尾.

2、 Before the introduction of antisepsis, laparotomy was not usually performed.

在发明抗菌法以前,开腹手术是不常做的.

3、 Surgical Dressings, Laparotomy, Cotton Wool, Plasters , Tapes, Bandages, Surgical Clothes.

采购产品外科的穿衣,剖腹手术,羊毛,石膏,音带,绷带,外科的衣服.

4、 Objective To compare the results of laparoscopy and laparotomy in cystectomy of benign ovarian cysts.

目的比较腹腔镜术与剖腹术两种手术方法行良性卵巢囊肿剥除术的效果.

5、 Early exploratory laparotomy and subsequent treatment are the keys to prevent recurrence and decrease the mortality.

及早剖腹探查及后续治疗是防止复发、降低死亡率的关键.

6、 At laparotomy, ileoileocolic intussusception led by an ileal polyp was found.

剖腹探查发现长段回肠-回肠-结肠型肠套叠,且肠套叠内层中有回肠肿瘤.

7、 Laparotomy revealed mesenteric cyst with jejunal obstruction.

剖腹探查显示肠系膜囊肿合并空肠梗阻.

8、 This patient underwent an emergency laparotomy and D 1 subtotal gastrectomy.

胃镜下发现胃癌之后,意外于计算机断层检查发现胃癌破裂.

9、 At laparotomy, duodenal diverticulitis and one enterolith obstructing the distal ileum were found.

术前诊断为十二指肠憩室病合并肠阻塞,于是我们进行小肠切开并摘除肠石.

10、 All the patients with laparotomy died within 3 months after operation.

单纯剖腹探查者5例,均于3个月内死亡.

11、 The suggestion of exploratory laparotomy was informed.

建议剖腹探查术.

12、The redness of umbilicus diminished gradually after laparotomy.

肚脐发红的情况在剖腹手术后逐渐消失.

13、Conclusions Pelvic adhesion is the primary reason of conversion to laparotomy during gynecological laparoscopic surgery.

结论妇科腹腔镜中转开腹的主要原因为盆腹腔粘连.

14、A laparotomy was performed and the tumor was resected.

遂行剖腹探查及肿瘤切除.

15、Methods: The clinical data of laparoscopic cholecystectomy (LC) converted laparotomy were analyzed retrospectively.

方法对 LC 中4例中转开腹手术的临床资料进行回顾性分析.

16、Typical locations for endometriosis may include: ovaries, uterine ligaments, rectovaginal septum, pelvic peritoneum and laparotomy scars.

子宫内膜移位症发生的典型部位是卵巢、子宫韧带、直肠阴道隔、骨盆腹膜、剖腹术瘢痕.

17、At laparotomy , the intussusception was already reduced, but a large cecal tumor was found.

手术中发现肠套叠已经复位,但在盲肠有一个相当大的肿瘤.

18、Can't we just use laparotomy sponges to stop the bleeding?

我们不能用腹腔手术棉球来止血 吗？

以上是简答网为您整理的laparotomy怎么读的相关信息，希望对大家有一定的帮助。

<https://dict.jiandongshicai.cn/laparotomy>