

《单词百科:histologically是什么意思?histologically怎么发音?histologically的解释和用法》

英语单词histologically是什么意思?histologically怎么读?histologically怎么发音?简答网为您整理了histologically的解释、用法、例句、词组等相关学习资料。下面跟小编一起来看看吧!



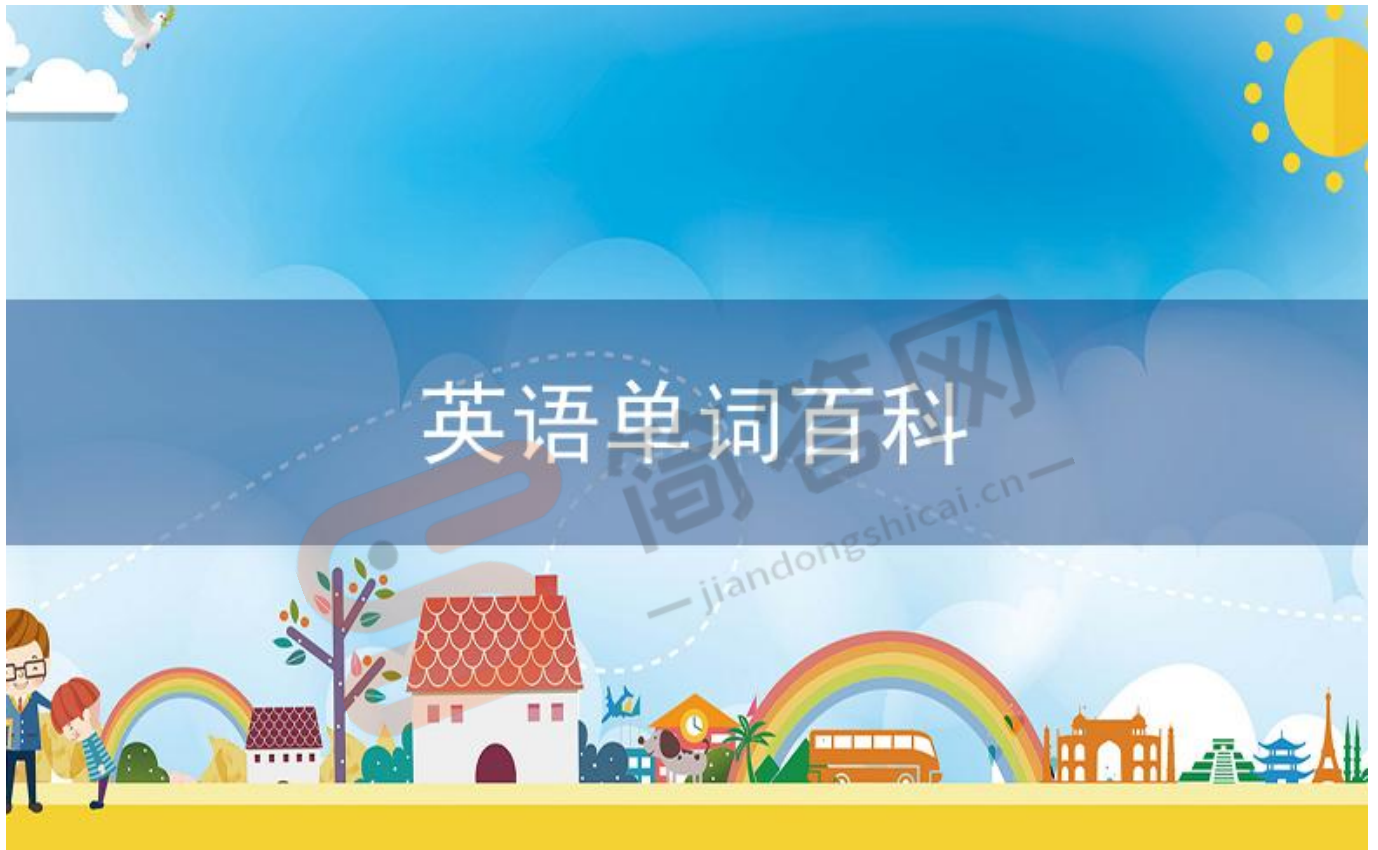

histologically怎么读

histologically的读音:[h ɪ 'st ɒ l ə d ʒ i]

histologically的意思

1、[医]adv.组织学上地，组织结构上地;

histologically的双语例句

1、Cystic nephroma is a rare renal neoplasm which is usually benign histologically.

摘要囊肿性肾细胞瘤是一种少见的肾脏肿瘤,且在组织学上通常呈现良性.

2、Histologically, the skin SLE may demonstrate a vasculitis and dermal chronic inflammatory infiltrates, as seen here.

病理学上, SLE患者皮肤可表现为脉管炎和真皮慢性炎性浸润, 如图所示.

3、They are small round cell tumors that are highly cellular and resemble medulloblastomas histologically.

它们是小圆细胞肿瘤,细胞密度大,在组织学上类似髓母细胞瘤.

4、Sarcoidosis is an idiopathic systemic disease characterized histologically by the formation of non-caseating granuloma.

结节病是一种组织学上以非干酪化性肉芽肿形成为主要特征的特发性系统性疾病.

5、Necrosis of liver parenchyma was observed both grossly and histologically.

肝实质的坏死看起来粗而且具有组织性.

6、Here is another follicular a follicular adenoma histologically that is surrounded by a thin white capsule.

另例滤泡状腺瘤,有薄层白色包膜包绕.

7、Histologically, the esophageal epithelium consists of two zones, the basal and differentiated zones.

从组织学上讲,食管上皮细胞由两层组成,基底层和分化层.

8、Objective To study the protective effects of GWYQT on alcohol-induced gastric mucosa damage of rats histologically.

目的研究预先给予健胃益气汤对大鼠无水乙醇致胃粘膜损伤的保护作用.

9、Histologically, they were all diffuse non-Hodgkin lymphoma.

组织学上均为弥漫型非何杰金氏淋巴瘤.

10、Liver is divided histologically into lobules.

肝在组织学上分为无数的肝小叶.

11、Methods: Retrospectively reviewed the CT images of 6 patients with histologically proven pseudomyxoma peritonei.

方法:

回顾性分析6例经手术病理证实的腹膜假粘液瘤的CT表现,并与手术病理对照分析.

12、Histologically, a variety of mature tissue elements may be found.

组织学上,可见多种成熟组织成分.

以上是简答网为您整理的histologically怎么读的相关信息,希望对大家有所帮助。查看更多关于histologically的用法、histologically的释义、histologically的相关详情请点击：<https://dict.jiandongshicai.cn/histologically>

