

《单词百科:hyperemia是什么意思?hyperemia怎么发音?hyperemia的解释和用法》

英语单词hyperemia是什么意思?hyperemia怎么读?hyperemia怎么发音?简答网为您整理了hyperemia的解释、用法、例句、词组等相关学习资料。下面跟小编一起来看看吧!



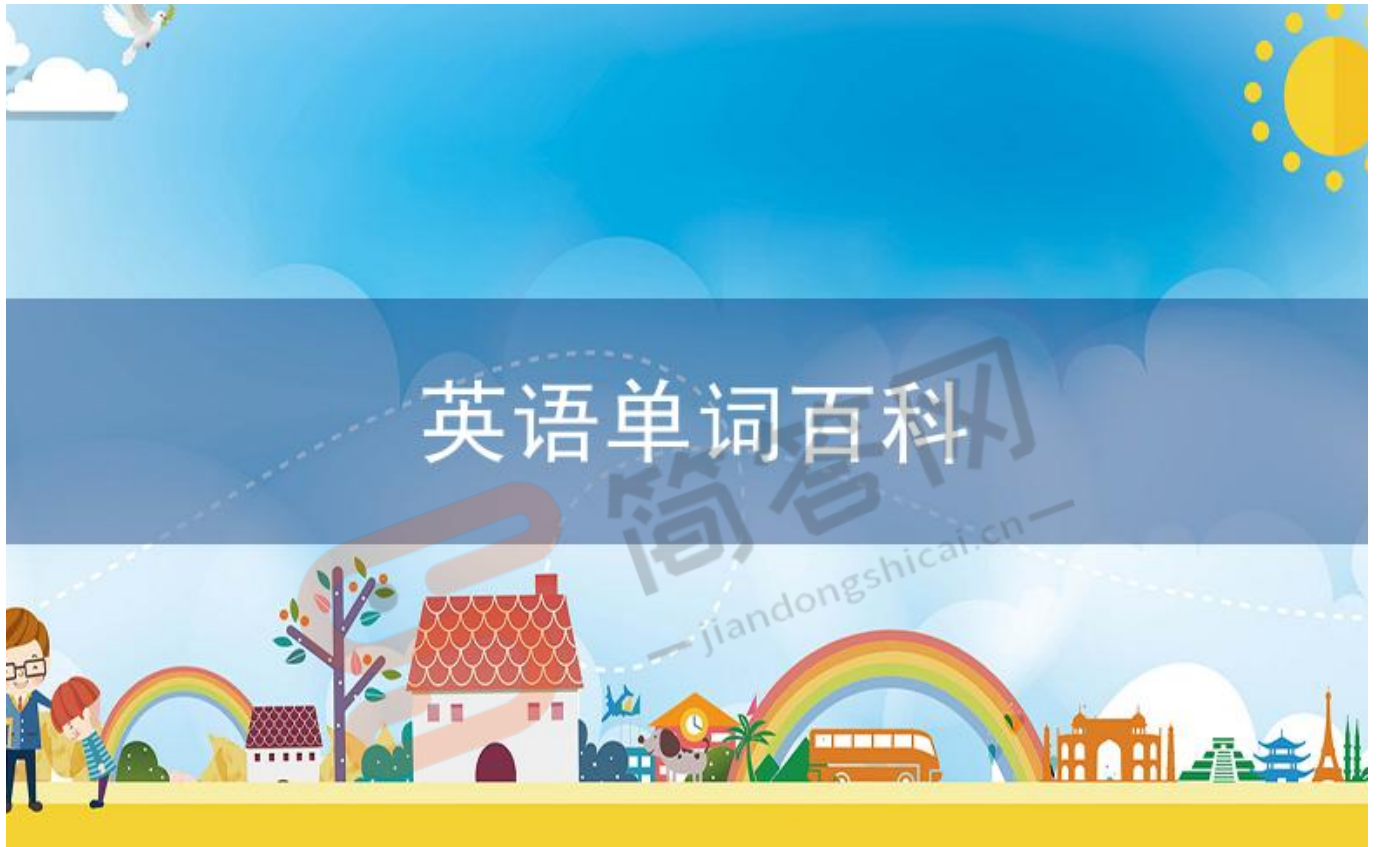

hyperemia怎么读

hyperemia的读音:[, haɪ pə 'ri:mɪ ə]

hyperemia的意思

1、n.充血;

hyperemia的相关词组

1、arterial hyperemia 动脉性充血;

2、hyperemia of bulbar conjunctiva 赤丝虬脉;目飞血;虬蟠卷曲;白睛红赤;

hyperemia的近义词

1、hyperaemia n.充血;

hyperemia的双语例句

1、The cardinal performance sinks to accumulate for the salt cystic kidney uric acid, swell, hyperemia, bleed.

主要表现为肾尿酸盐沉积, 肿胀、充血、出血.

2、Esophagus mucous hyperemia was found in 3 patients.

鼻胃镜检查无1例鼻腔黏膜充血, 仅3例示食管黏膜充血.

3、The small intestinal mucosa demonstrates marked hyperemia as a result of ischemic enteritis.

小肠黏膜显示明显充血, 是局部缺血性肠炎的结果.

4、The ulcer is shallow and sharply demarcated, with surrounding hyperemia.

溃疡表浅、边界清晰, 周围有充血.

5、Tan-yellow plaques are seen in the lower esophagus, along with mucosal hyperemia.

食管下段可见黄褐色的斑块, 同时黏膜充血.

6、The infarcts seen here are yellow, with geographic borders and surrounding hyperemia.

图中的梗死灶为黄色, 境界清楚, 周围是充血带.

7、This stage is visually similar to reactive hyperemia seen in skin after prolonged application of pressure.

这个阶段的视觉类似反应性充血后出现皮肤长期应用的压力.

8、The colonoscopic findings showed mucosal hyperemia, edema, erosions, ulcerations, nodular hyperplasia, pseudopolyps and stricture.

结肠镜表现为黏膜充血水肿、糜烂、溃疡以及结节状增生、假息肉、肠腔狭窄等.

9、To master concept, causes, pathologic changes, and effects to body of hyperemia and congestion.

掌握充血及淤血的概念、原因、病理变化及对机体的影响.

10、There are marginal hyperemia and pain , itching , burning sensation as symptoms.

睑缘充血、主觉痛痒及烧灼感.

11、Results: After treatment, the superficial dermis became edema and hyperemia which vanished 3 days later.

结果: 治疗后见真皮浅层水肿,轻度充血.3天左右充血水肿消退或轻微.

12、Oral bacteria also read quite common, mainly manifested erosive oral mucosa, hyperemia, have cheese-like cover.

口腔白色念菌也相当常见, 主要表现为口腔黏膜糜烂、充血、有乳酪状覆盖物.

以上是简答网为您整理的hyperemia怎么读的相关信息, 希望对大家有一定的帮助。查看更

多关于hy

peremia的用法、hy

peremia的释义、hyperemia的相关详情

请点击：<https://dict.jiandongshicai.cn/hyperemia>