

《单词百科:forearm是什么意思?forearm怎么发音?forearm的解释和用法》

英语单词forearm是什么意思?forearm怎么读?forearm怎么发音?简答网为您整理了forearm的解释、用法、例句、词组等相关学习资料。下面跟小编一起来看看吧!



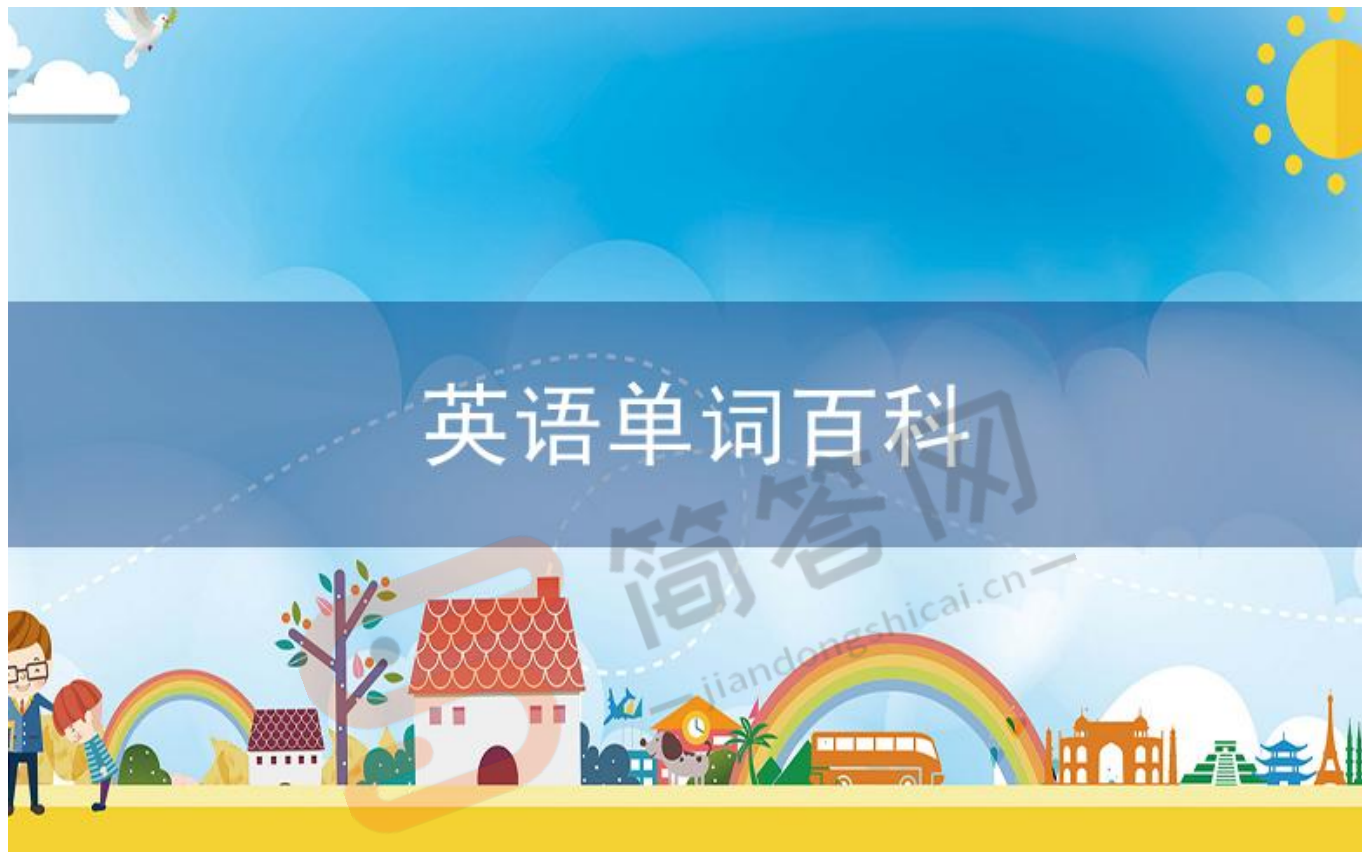

forearm怎么读

forearm的读音:[' f ɔ : r ɑ : m]

forearm的意思

- 1、n.前臂;
- 2、v.预先武装;准备;

forearm的近义词

- 1、alert adj.警惕的;警觉的;戒备的;注意到;意识到
- 2、forewarn vt.预先警告, 事先告知;

- 3、**prepare** v.把…准备好;为…做准备;预备饭菜;调制;
- 4、**prime** adj.主要的;基本的;最好的;首选的;
- 5、**tip off** 因倾斜而使掉下来;暗示, 警告;

forearm的双语例句

1、Objective: To analyse and report the reconstruction of forearm function by fibular transfer with vascular anastomoses.

文摘: 目的:分析和报道吻合血管的腓骨移植重建前臂功能的效果.

2、I struck it away and got a bite on my forearm.

我把它打跑了, 但小臂被咬了一口。

3、Objective To discuss clinical outcomes of the surgical treatment of early ischemic contracture in the forearm.

目的探讨前臂缺血性肌挛缩早期显微外科治疗的临床意义及治疗效果.

4、He leaned over and reached into the glove compartment, his forearm accidentally brushing across her thigh.

他俯身伸手探到前面的杂物箱中, 前肘无意中擦过她的大腿.

5、Conclusion Comprehensive therapy is effective on forearm extensor myotenositis.

结论综合治疗前臂伸肌腱周围炎康复效果显著.

6、Objective To observe the effect of comprehensive therapy on forearm extensor myotenositis.

目的观察综合疗法治疗前臂伸肌腱周围炎的康复效果.

7、Jump up, elbow flexion (forearm back), also back up the wrist.

跳起时, 屈肘 (前臂向后), 手腕也向后翻.

8、He layat full length upon his stomach , his head resting upon his left forearm.

他的脊背朝天,四肢伸展,头枕着左臂,直挺挺地趴伏着.

9、He has a laceration on his right forearm.

他右前臂有一处裂伤.

10、I'm not very accurate with a forearm pass.

我用前臂式传球法传球,不是传得很准确.

11、How did you come by that scar on your forearm?

你臂上的伤疤是怎样来的?

12、Smaller displays could be wrapped around a person's forearm or incorporated into clothing.

尺寸较小的显示器可以卷绕在手臂上,或是与衣服结合.

13、Objective : To offer a method for the large soft tissue defect in forearm after scar excised.

目的: 前臂瘢痕切除后,为创面修复提供简单、想的治疗方法.

14、I like to use a forearm pass.

我喜欢用前臂式发传球.

15、Forearm intramedullary nails included Rush pins, Street pins, Sage pins, and so on.

尺桡骨骨折的髓内钉治疗包括具有代表性的Rush钉、Street钉、Sage钉等.

16、The biopsy was taken from left forearm.

活检组织取自左前臂.

17、Objective: Summarizing experience of repairing oral and maxillofacial defects by radial forearm free flap.

目的: 总结用前臂桡侧游离皮瓣修复口腔颌面软组织缺损的经验.

18、My forearm deflected most of the first punch.

我用前臂挡开了第一拳的大部分力道.

以上是简答网为您整理的forearm怎么读的相关信息，希望对大家有一定的帮助。查看更多关于forear

m的用法、forearm的释义、fo

rearm的相关详情请点击：<https://dict.jiandongshicai.cn/forearm>

